

FIG. 1A

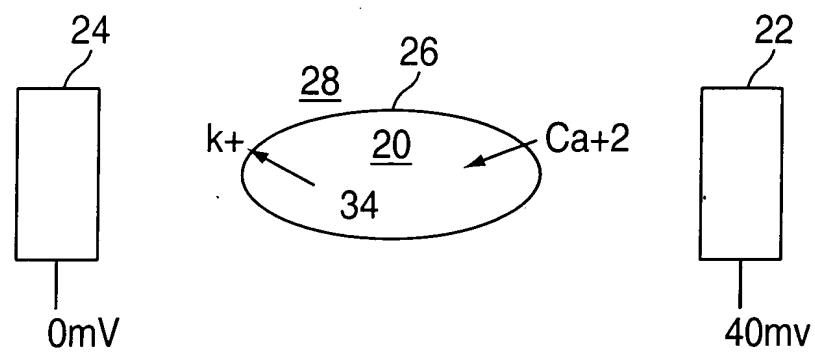

FIG. 1B

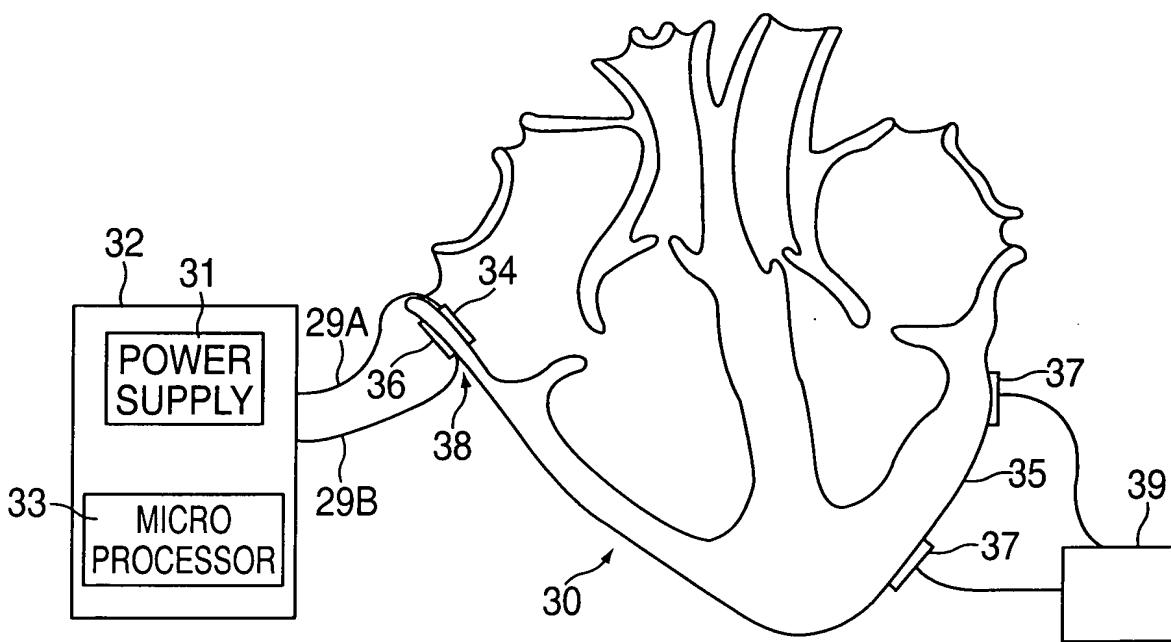

FIG. 2

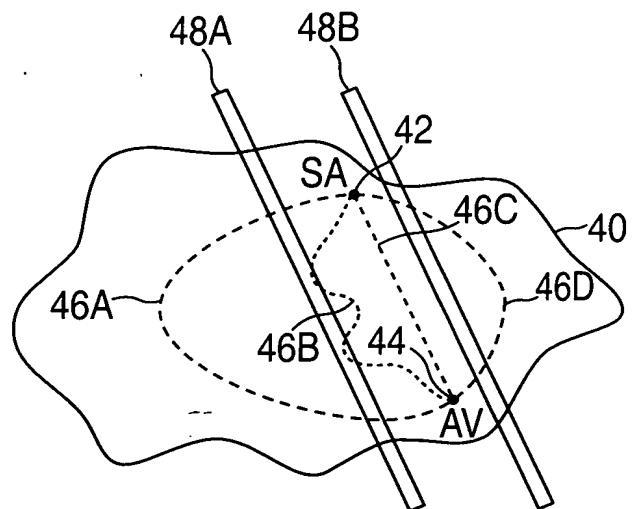

FIG. 3

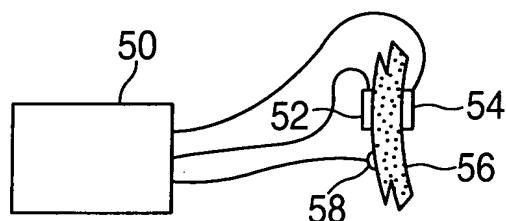

FIG. 4A

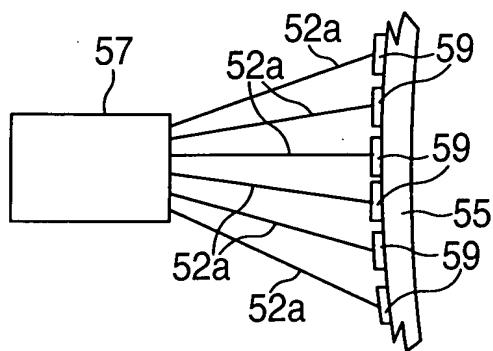

FIG. 4B

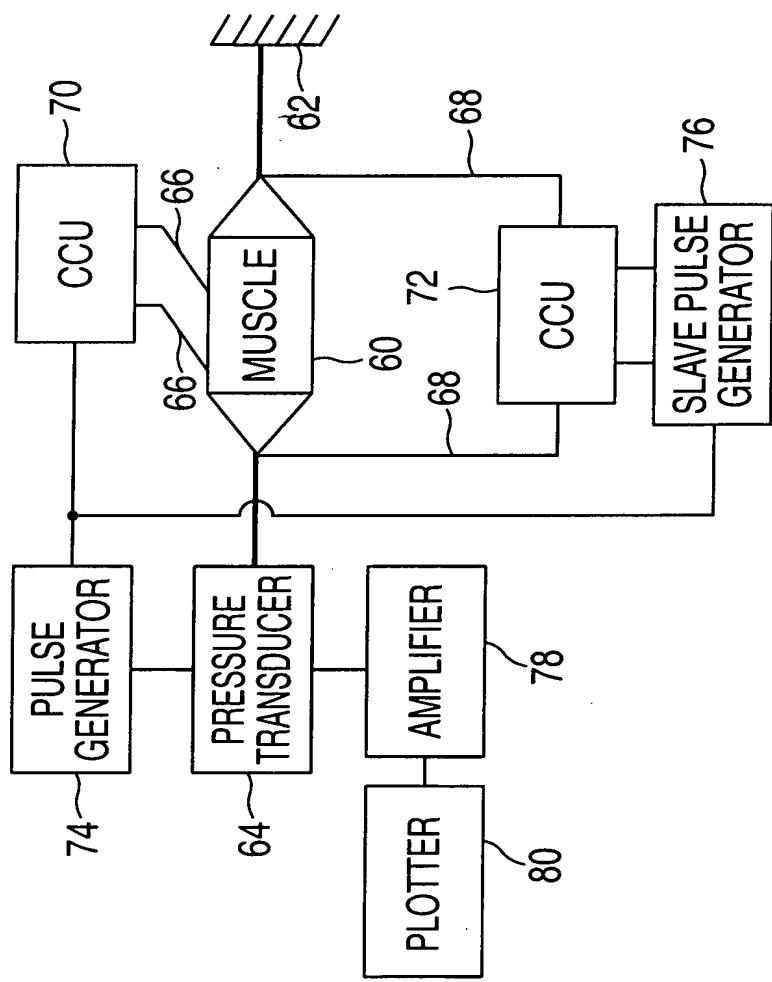

FIG. 5

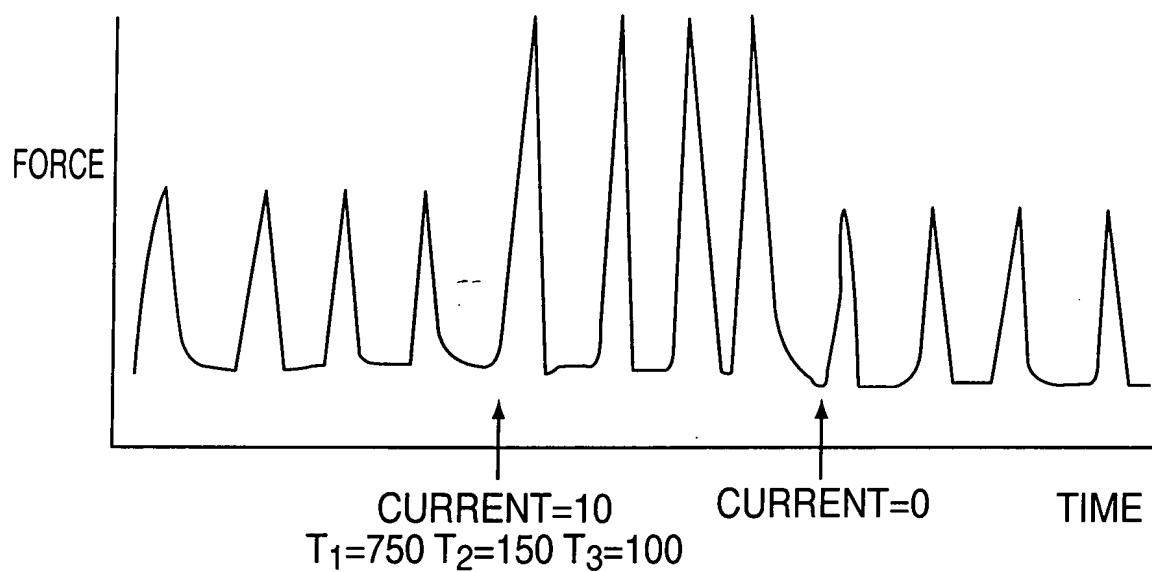

FIG. 6A

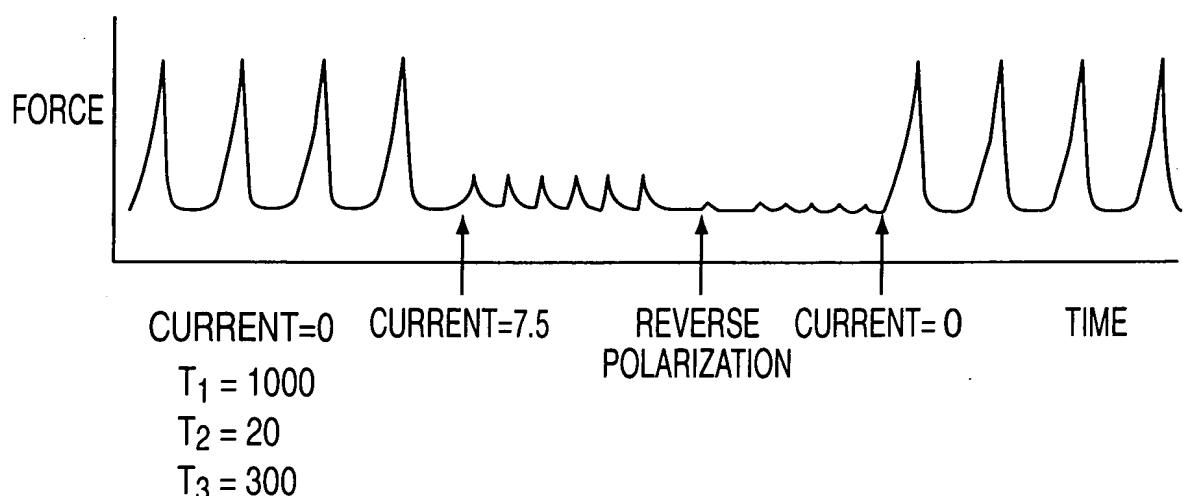

FIG. 6B

6/25

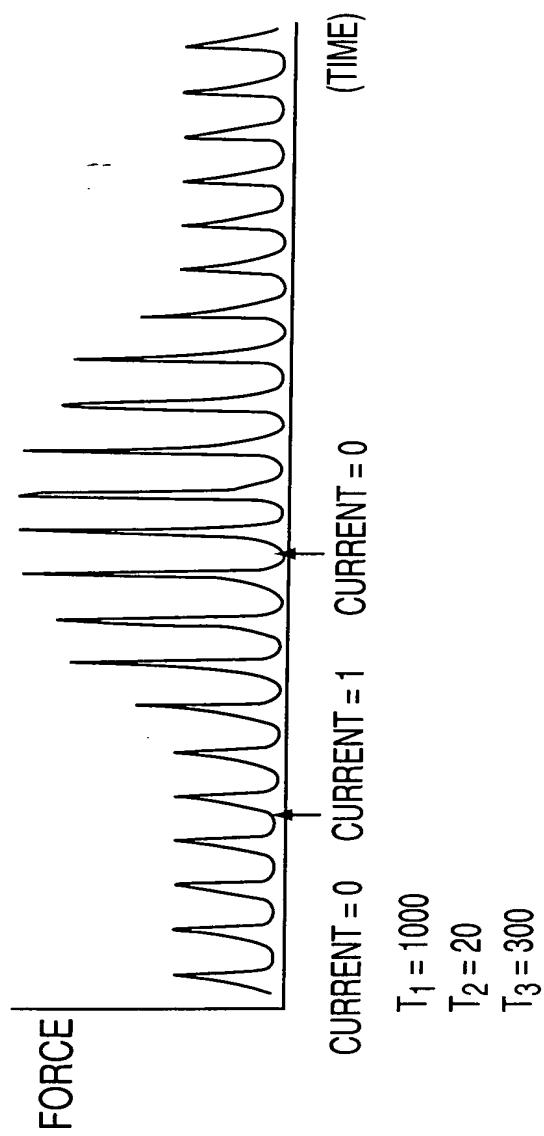

FIG. 6C

7/25

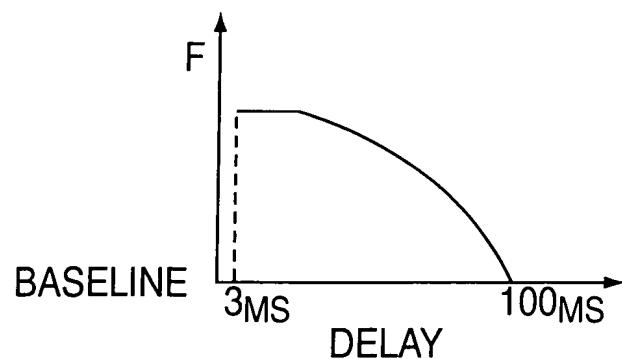

FIG. 7A

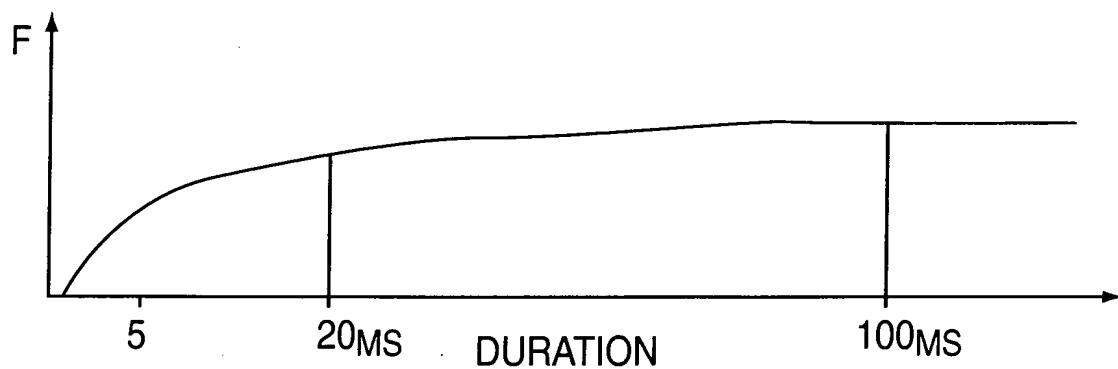

FIG. 7B

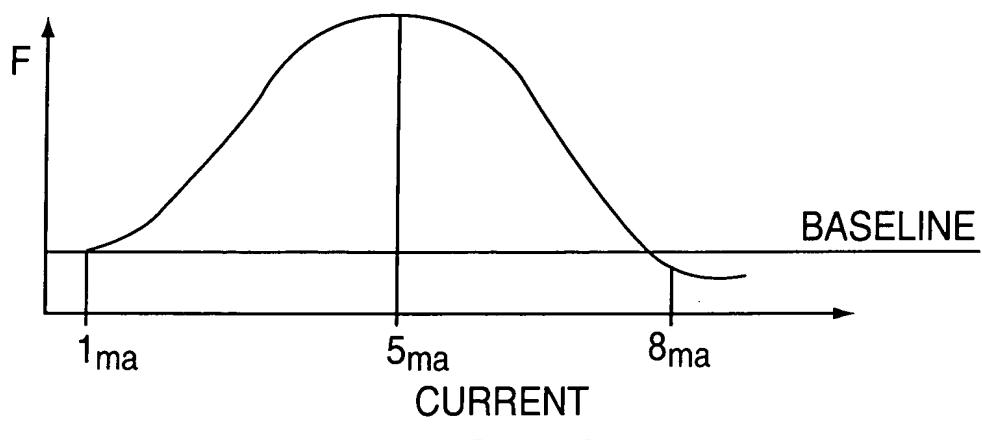

FIG. 7C

8/25

EFFECT ON PULSE RATE

RIGHT ATRIUM MUSCLE



FIG. 8A

9/25

L.V. PAPILLARY MUSCLE



R.V. PAPILLARY MUSCLE

L.V. MYOCARDIUM



FIG. 8B

10/25



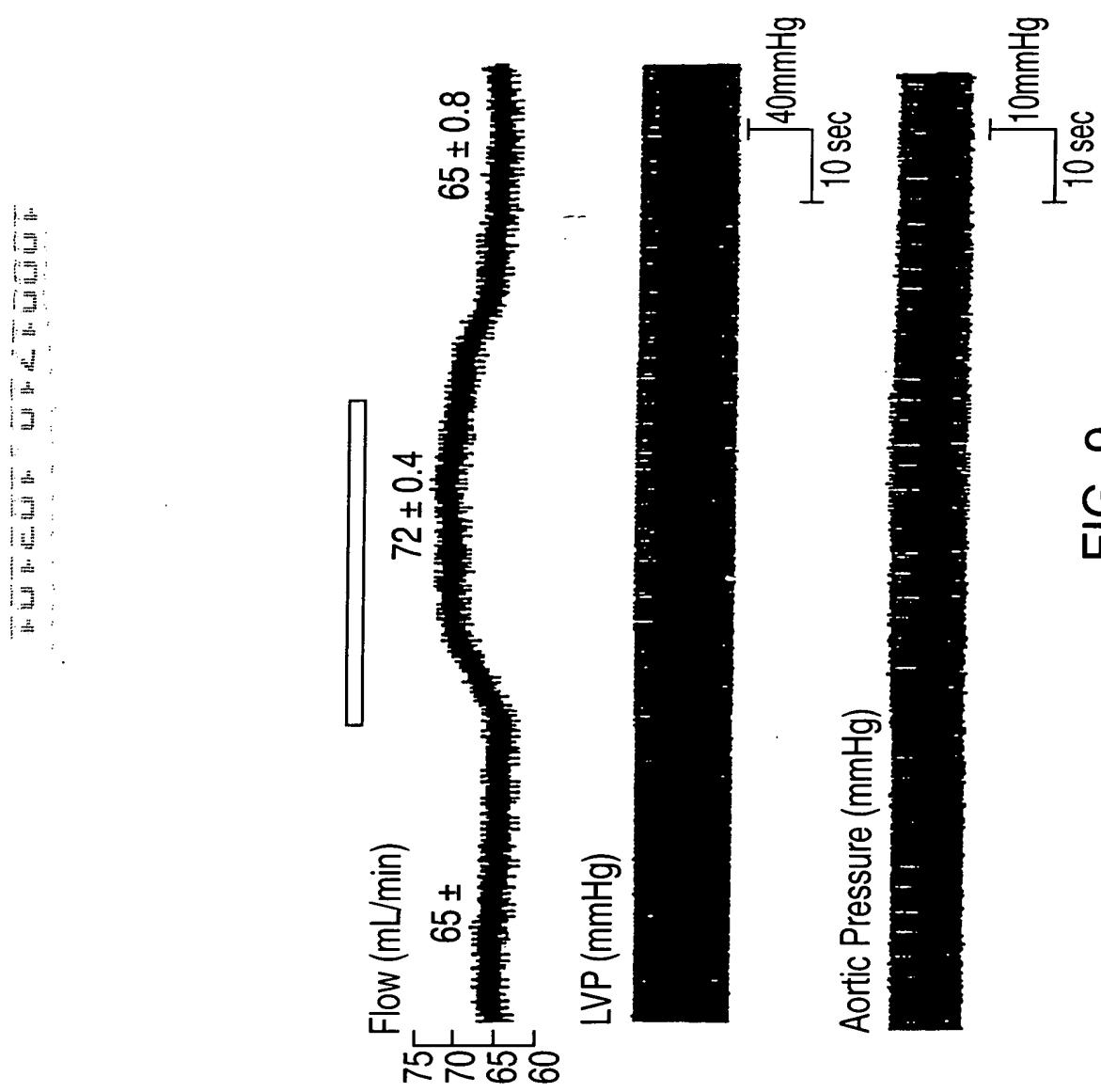

**FIG. 9**

11/25

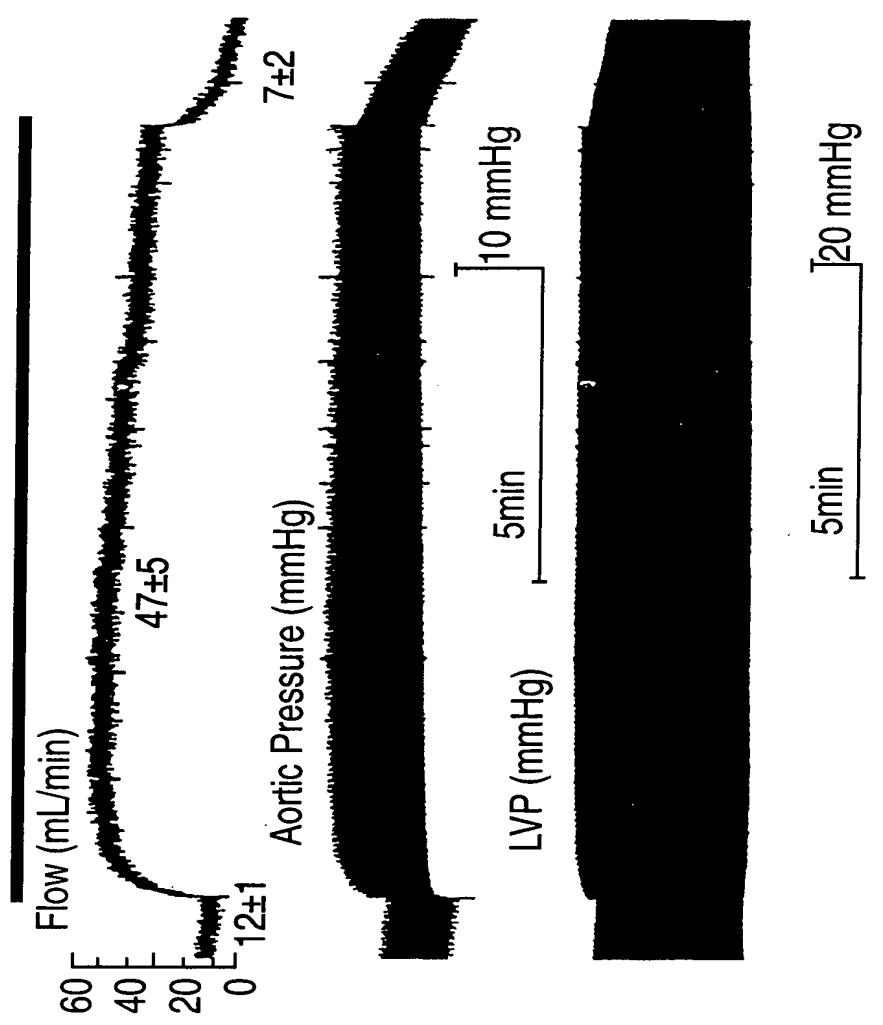

FIG. 10

12/25

Flow (mL/min) 69±0.4  
56±0.4  
59±1.0

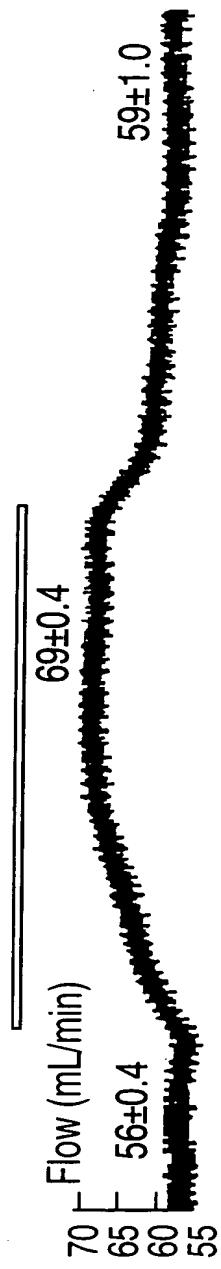

FIG. 11

13/25

Journal of Clinical Anesthesia  
Volume 10, Number 1, January 1998  
© 1998 by the Society of Clinical Anesthesiologists  
0898-2603/98/1001-0013\$15.00/0

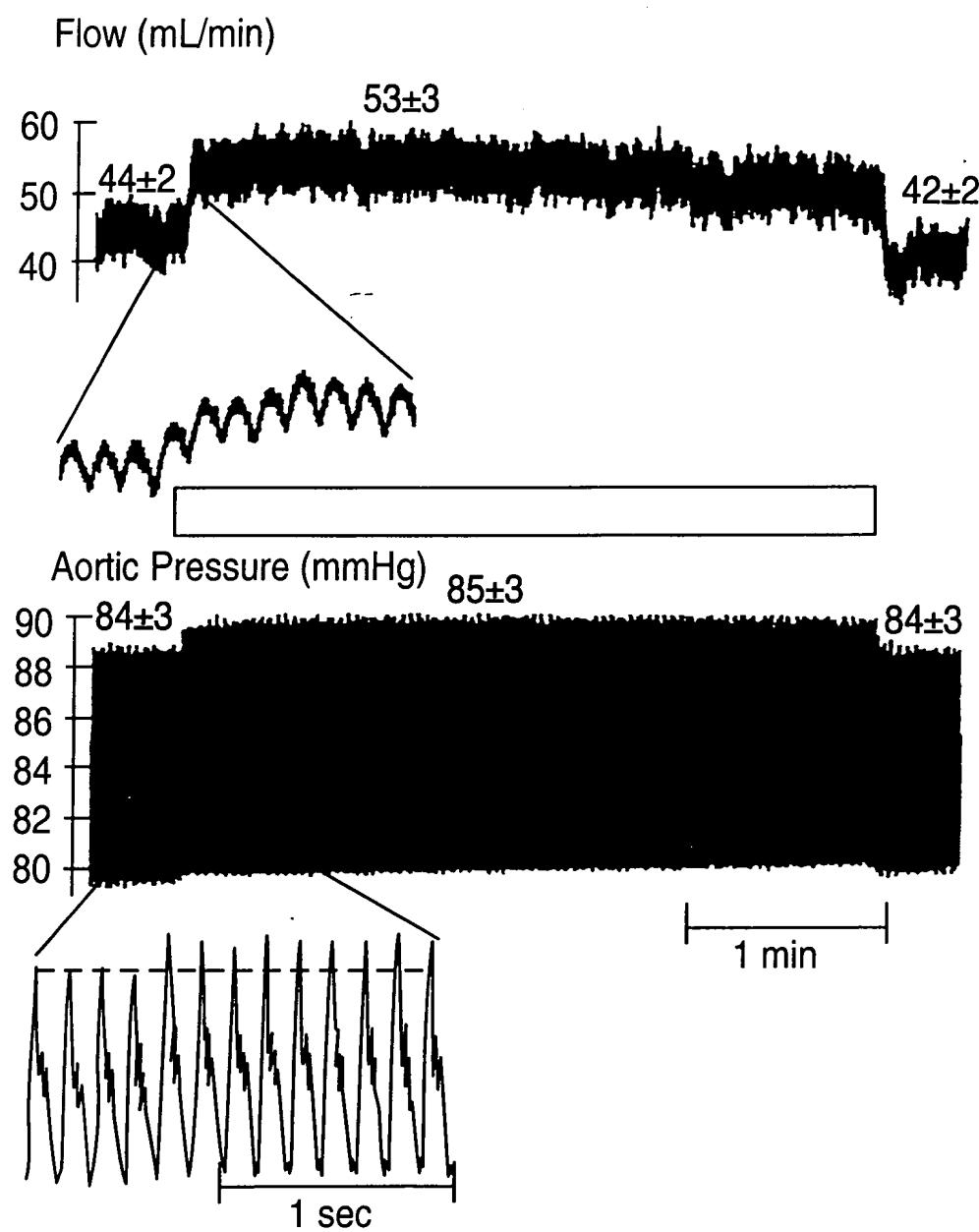

FIG. 12

14/25

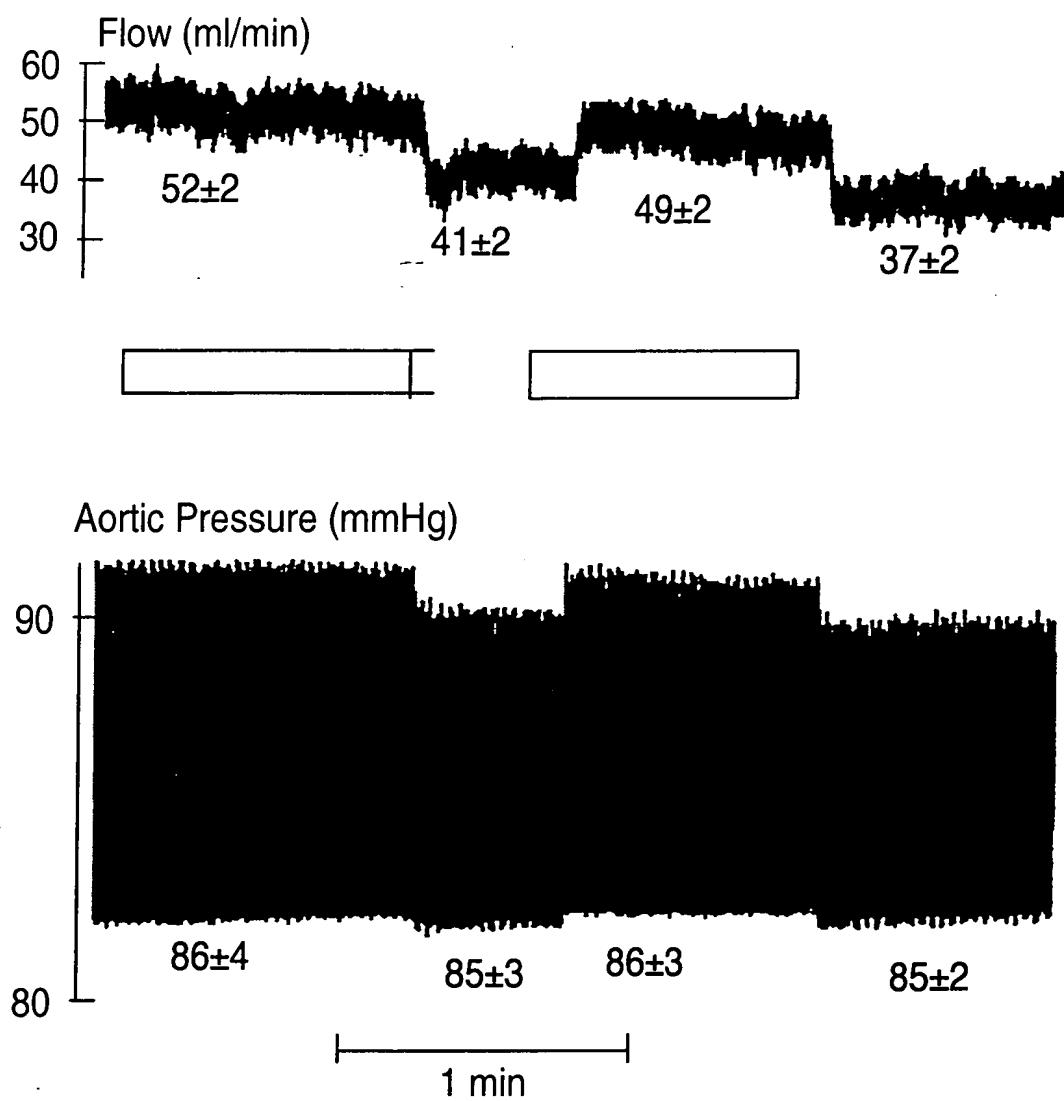

FIG. 13

15/25

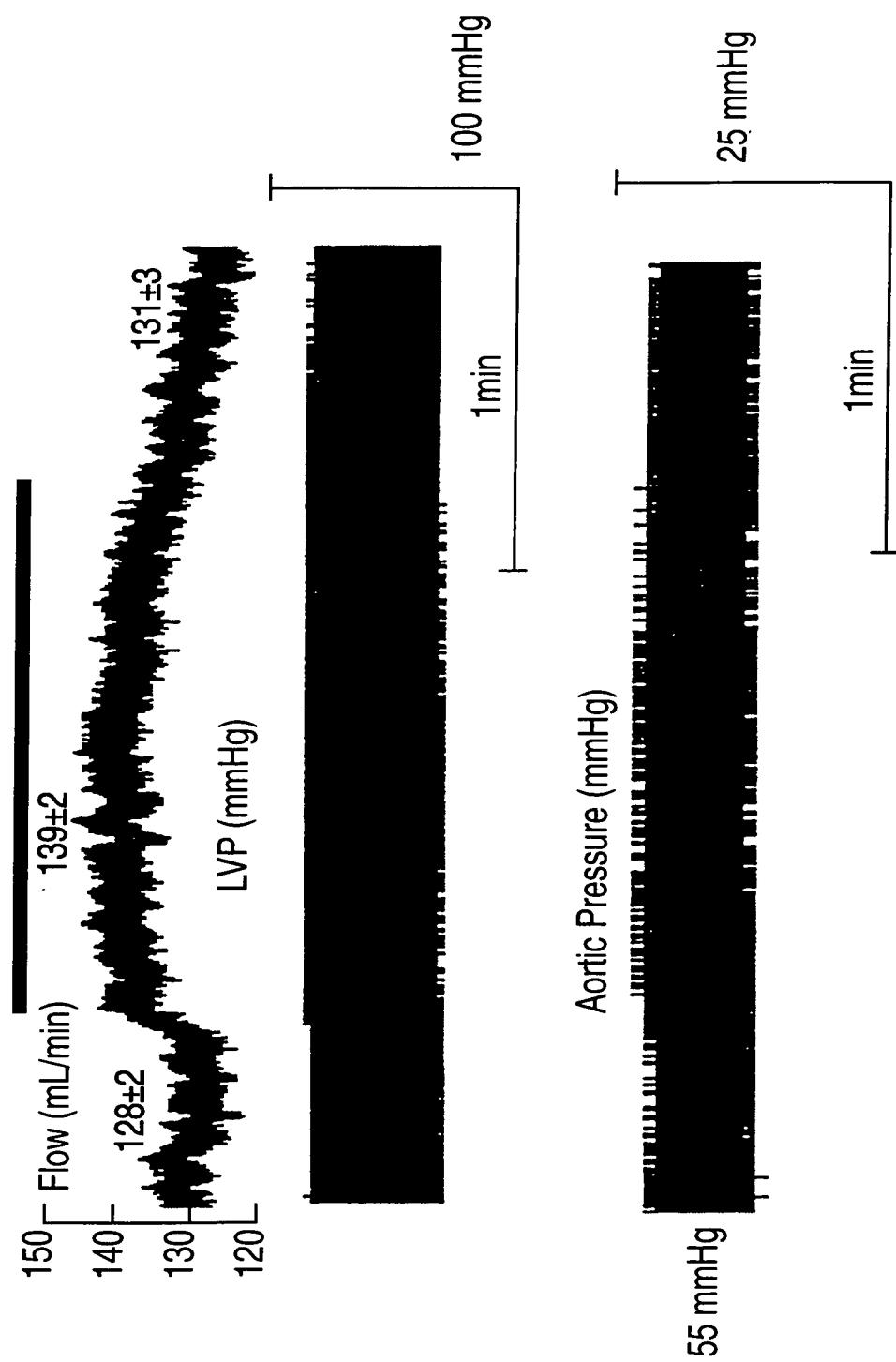

FIG. 14

16/25



17/25

Flow (mL/min) 114±2  
100±2  
100

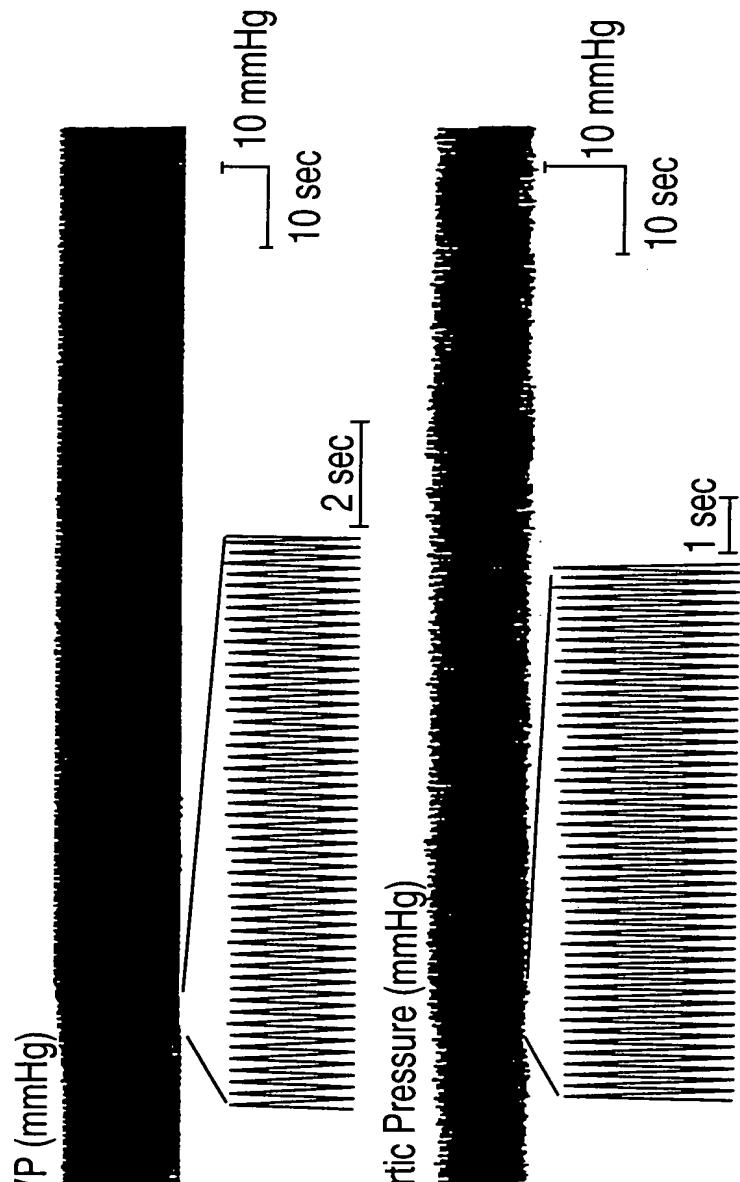

FIG. 16

18/25

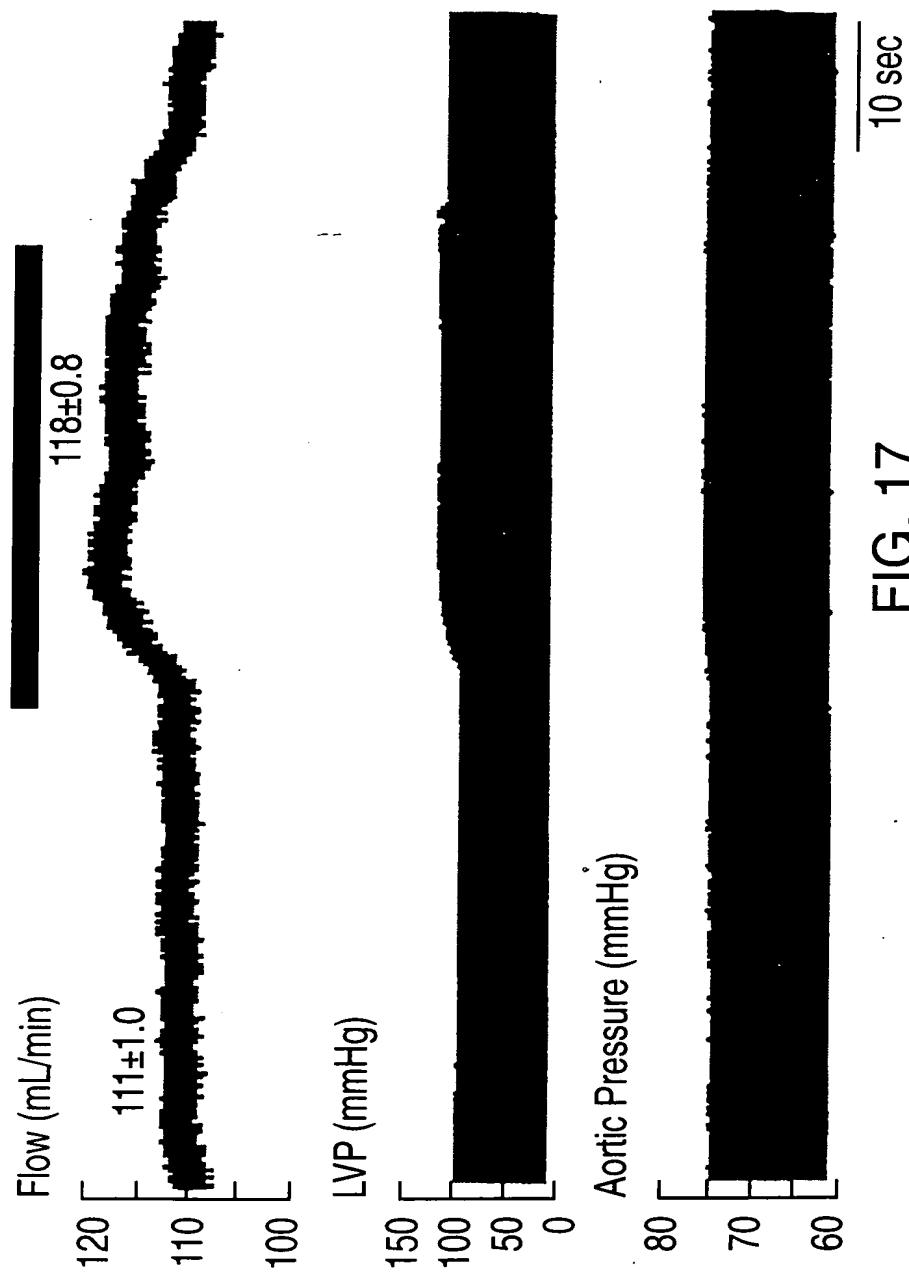

FIG. 17

19/25

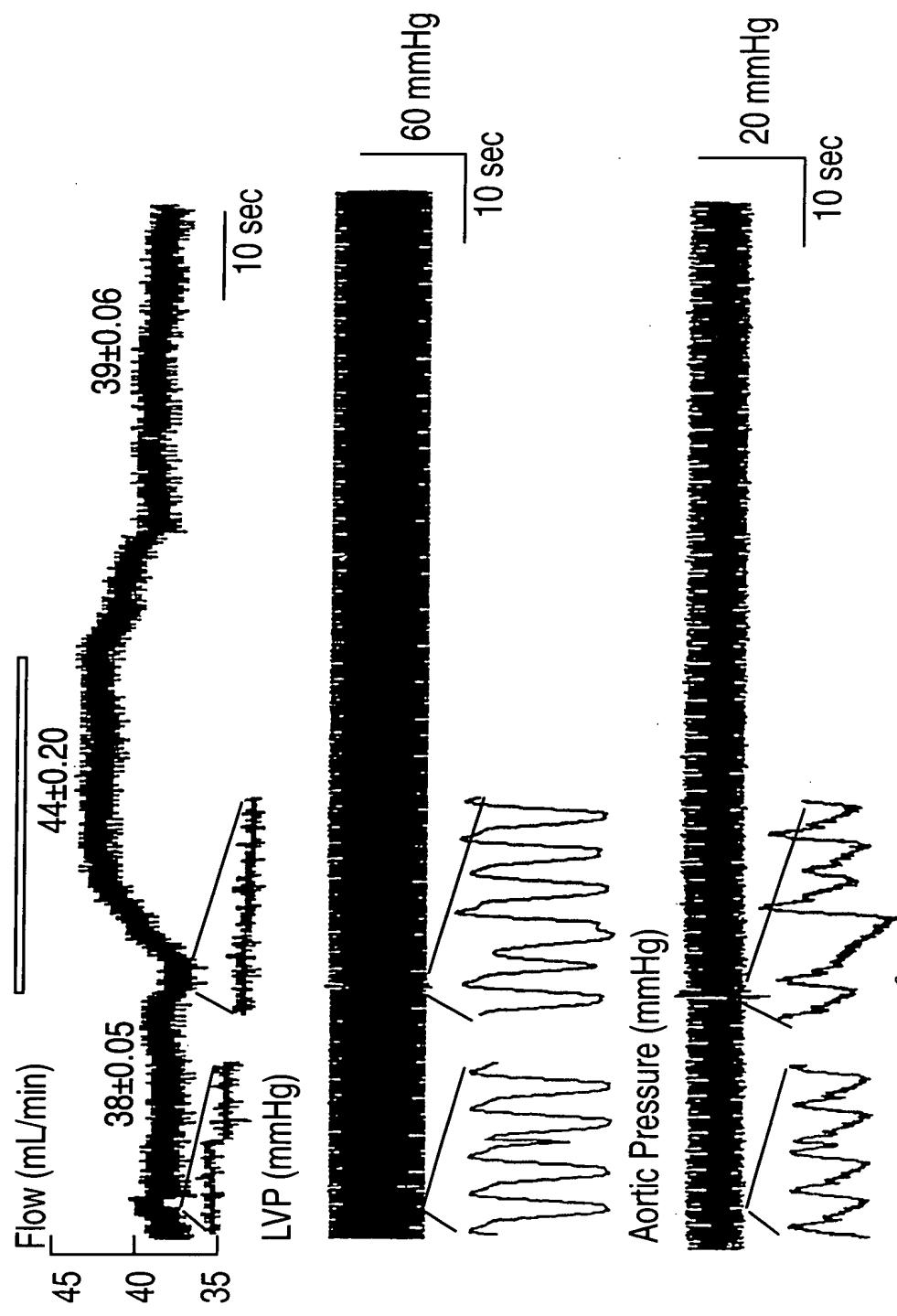

FIG. 18A

20/25

Flow (mL/min) Aortic Pressure (mmHg) LVP (mmHg)

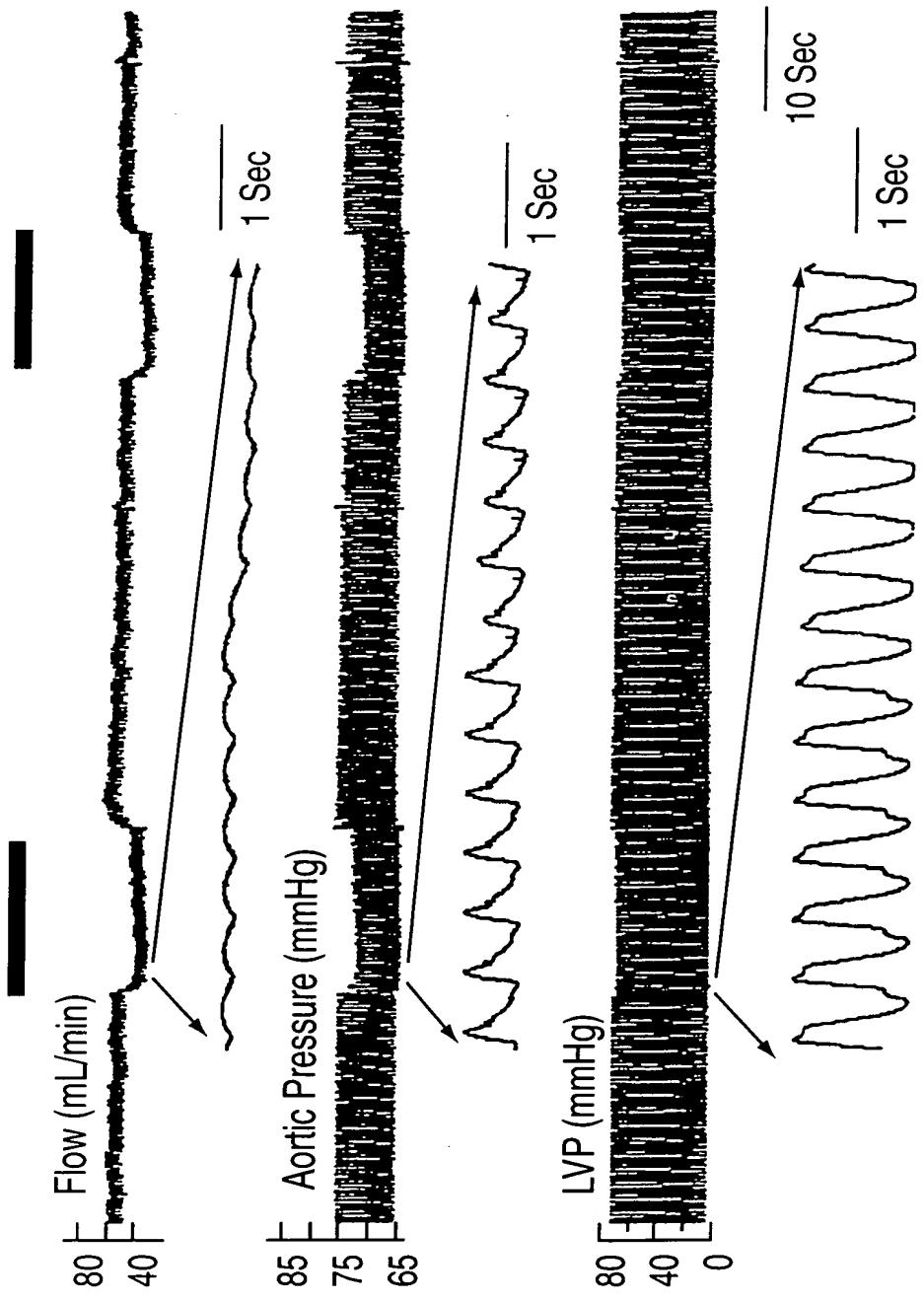

FIG. 18B

21/25

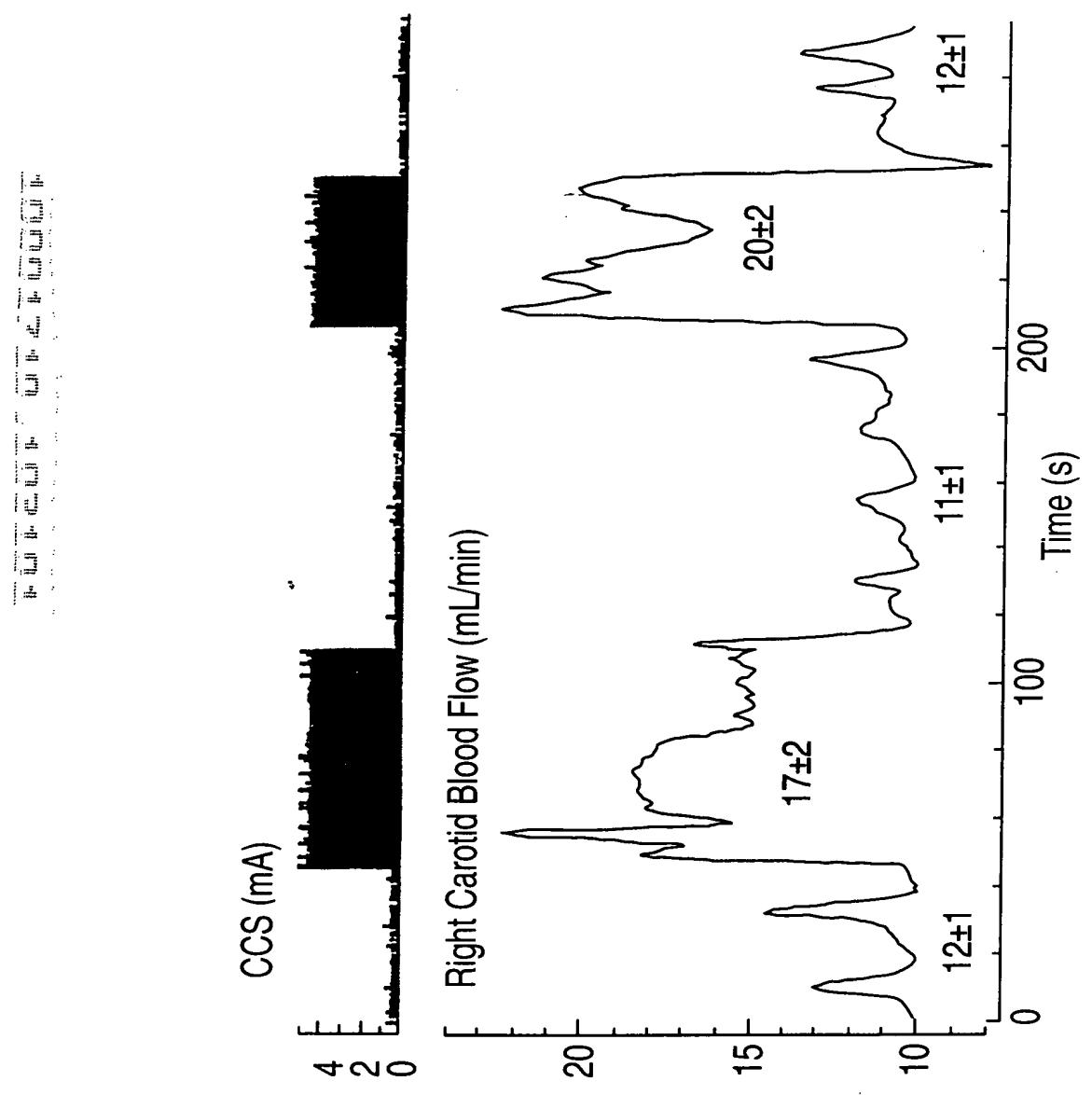

FIG. 19

22/25

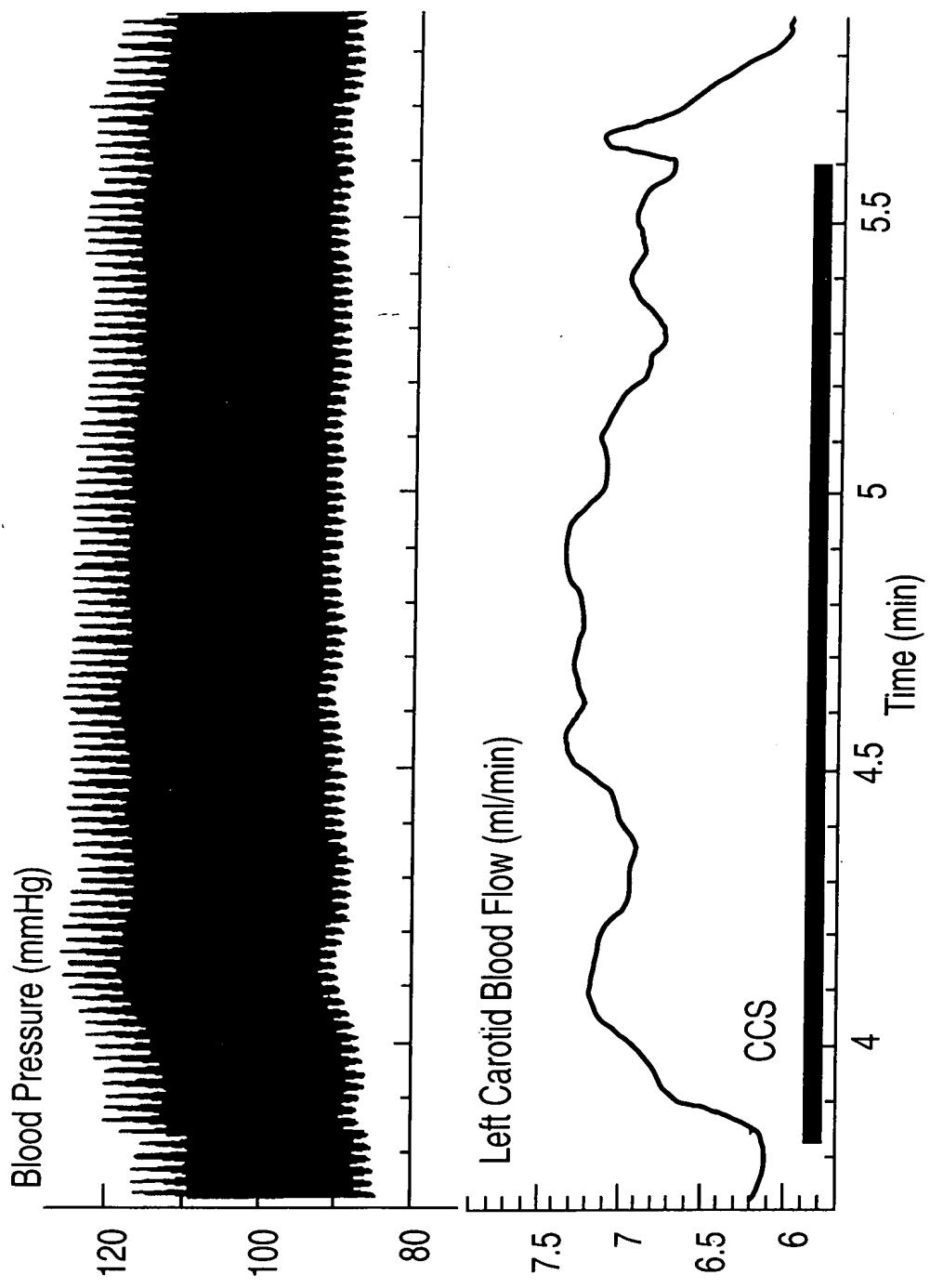

FIG. 20

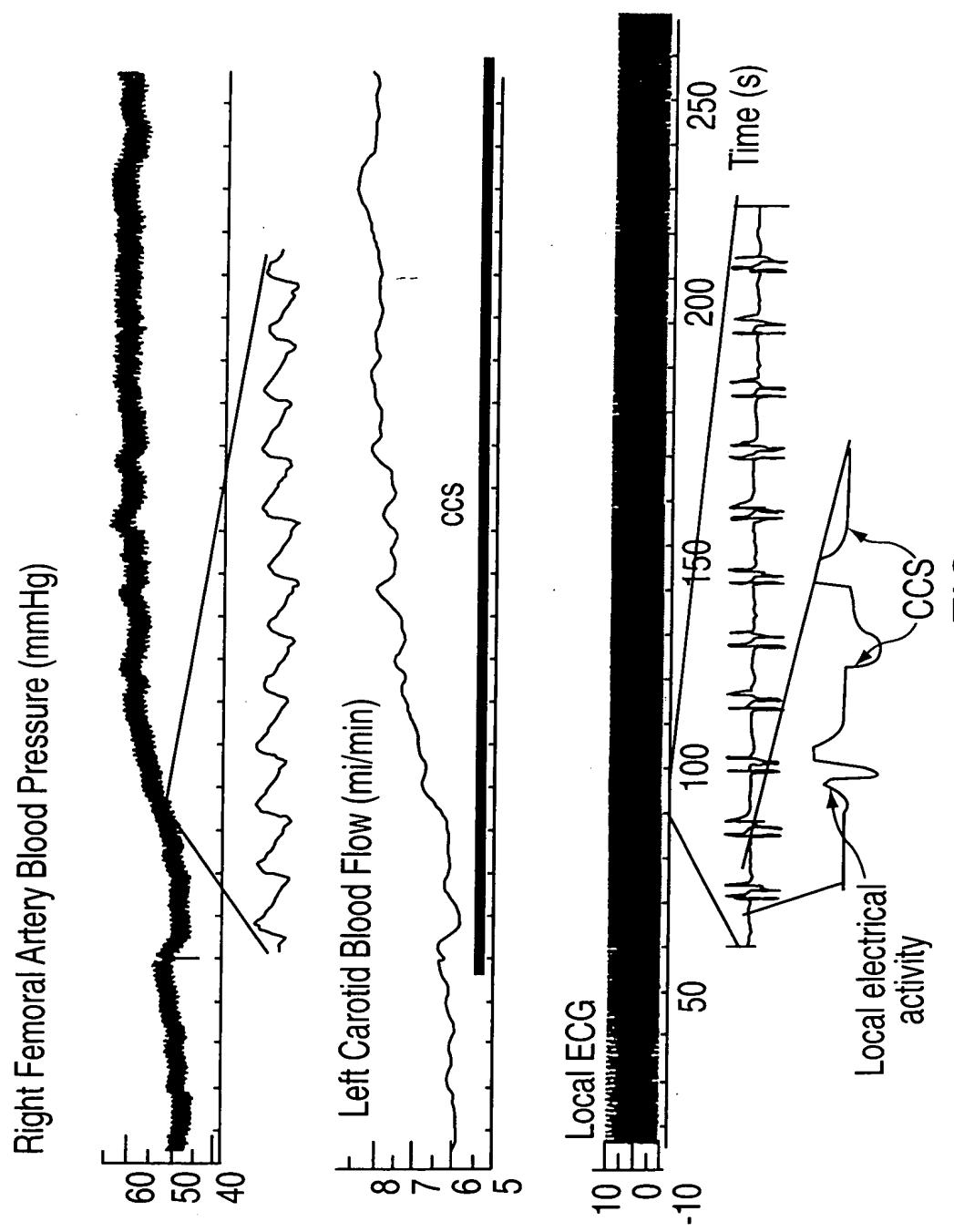

FIG. 21

24/25

100 200 300 400 500 600 700 800 900 1000 1100 1200 1300 1400 1500 1600 1700 1800 1900 2000

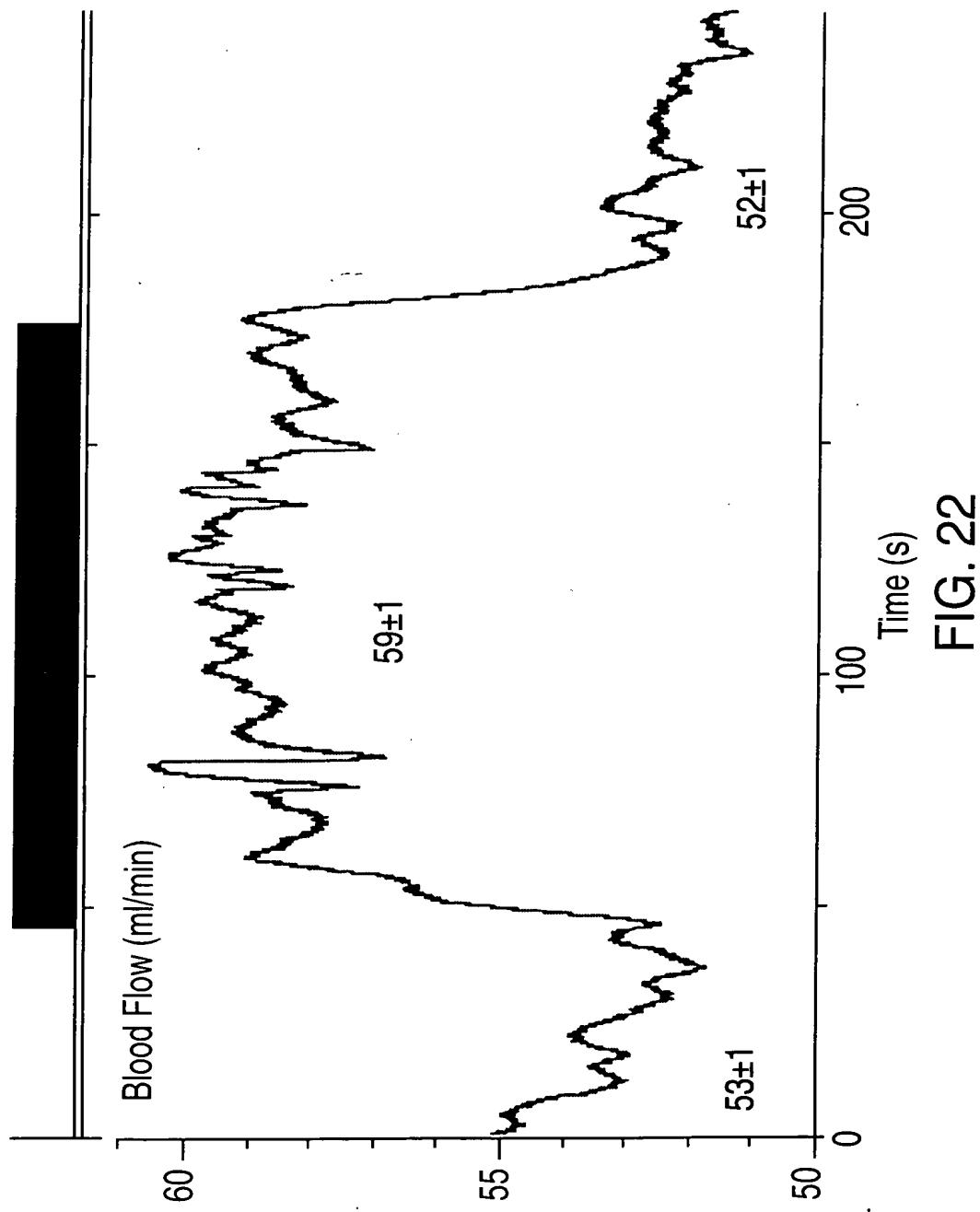

FIG. 22

25/25

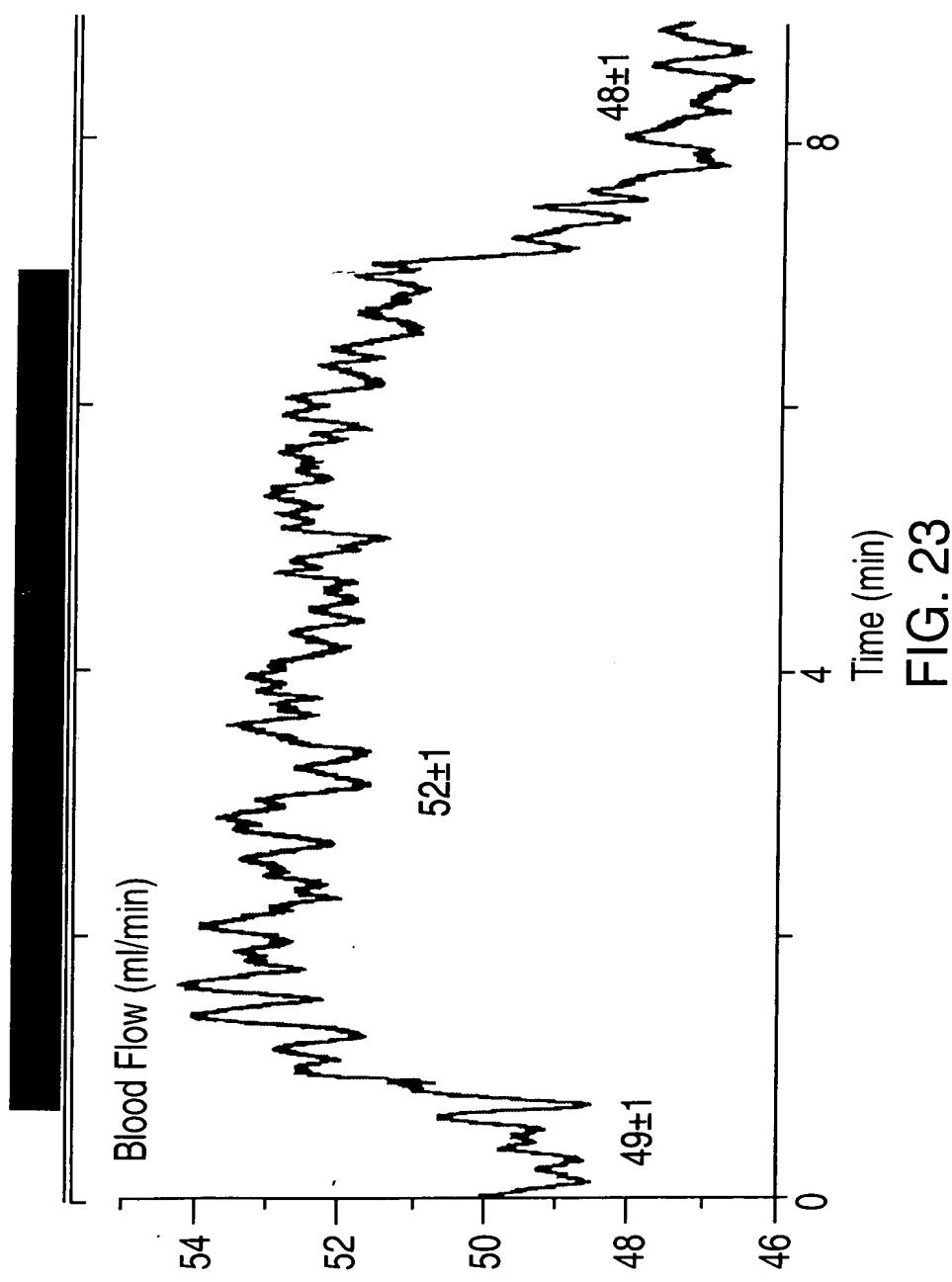

FIG. 23